





ANKLE FRACTURES

ICD-10-S82



DEFINITION

Classically called the 'Malleolar fractures', these are fractures of distal tibia/fibula or both

MECHANISM OF INJURY

- High-energy trauma in young patients (RTA)
- Low-energy twisting injuries in elderly

Management of patient as per ATLS protocols **Presentation:**

· Pain, swelling, deformity at the ankle

PHYSICAL EXAM Inspect

• Look circumferentially to rule-out an open fracture

Palpate

Tenderness at the ankle

 Rule out compartment syndrome when pain + on passive stretching of toes

Assess

- Any differences in pulse examination between extremities - Suspected vascular injury
- Inability to move toes actively Suspected
- Tendon injury/nerve injury Dislocated ankle

- A. Airway and cervical spine B. Breathing and ventilation
- C. Circulation and
- haemmorhage control
- D. Disability and neurological
- E. Exposure and environment control

Open fracture STW

Fasciotomy and external fixator application

Urgent reduction and immobilization

RADIOGRAPHS

· AP View (up to knee joint to look for high fibula fractures)

WEBERS CLASSIFICATION

- Lateral View
- Mortise view
- Stress views Weight-bearing and external rotation stress views in suspected syndesmotic injuries

INVESTIGATIONS

- Detailed assessment of fracture patho-anatomy
- To look for suspected posterior malleolar fracture
- To look for impaction
- Preoperative planning for operative approaches and fixation techniques

CT SCAN (DESIRABLE)

CLASSIFICATION

LAUGE HANSEN CLASSIFICATION

4 main fracture types based on mechanism of injury

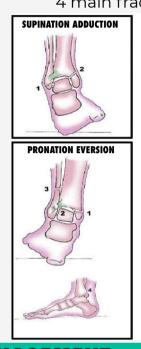

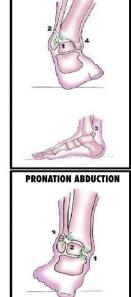

SUPINATION EXOROTATION

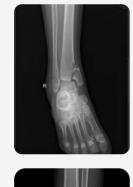

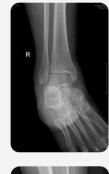

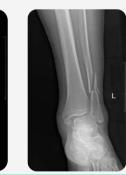

MANAGEMENT

GOALS OF TREATMENT

Restoration of joint stability

- · Anatomical reduction of the articular surface
- Maintenance of ankle joint and medial clear space
- syndesmotic joint

Choice of implant is related to

- Fracture pattern
- Degree of displacement
- Familiarity of surgeon Fibula (Lateral malleolus)
 - Anti-glide plating
 - Anatomical locking plates

Medial Malleolus

 Screws – ensure proximity to strong bone tibia plafond

IMPLANT OPTIONS

- lension band wiring
- Anti-glide plating (SAD injury)

Posterior malleolus

- Cancellous cannulated screws
- Buttress plating

Syndesmosis

- Screws
- Tightrope

Ankle spanning Ex-fix – for temporary splintage

Open fractures

Waiting for soft tissues to settle until definitive surgery

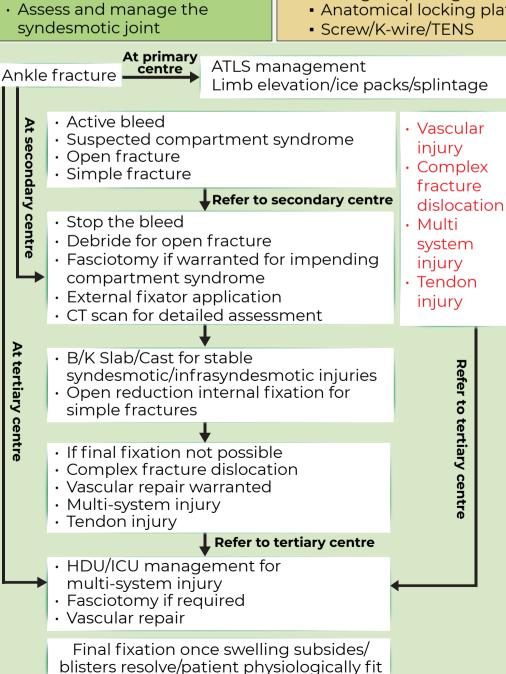

Ankle fracture X-Ray Ankle dislocated No dislocation Stable fracture Closed Reduction, check X-ray | Unstable fracture (Syndesmosis intact Medial joint space Assess need for external fixator – Skin condition/ maintained in stress swelling/blisters/compartment syndrome views) Open reduction internal fixation should be performed only after appearance of "wrinkle sign" B/K Slab Open reduction & internal fixation after CT scan Review in out patient Isolated Bimalleolar Trimalleolar department at 5-7 Medial/Lateral fractures fracture days malleolar fractures Re-assess the Single approach Dual approach fracture reduction MM-Antero-Fix simple fracture first whether satisfactory medial with (Usually fibula) screws Fix the second fracture (MM) LM - Lateral Yes check syndesmotic stability approach with antiglide If unstable – Fix with screws Convert to cast and plate/anatomical

Plan approach after CT assessment Dual approach

Try to fix -2 malleoli (LM + PM/MM + PM) from a single approach as per surgeon comfort, third malleolus by another approach

(2 preferable)/tightrope

Non weight bearing mobilisation and exercises should be initiated early. Hip, knee, toes ROM during cast application and ankle ROM after removal of plaster

ABBREVIATIONS

plate

AP: Antero-posterior **ATLS:** Advanced Trauma Life Support **HDU:** High Dependency Unit

ICU: Intensive Care Unit LM: Lateral malleolus MM: Medial Malleolar

PM: Posterior Malleolus **ROM:** Range of Motion RTA: Road Traffic Accident **SAD:** Supination Addiction TENS: Titanium Elastic Nail System

keep for 6 weeks

- 1. Meinberg EG, Agel J, Roberts CS, Karam MD, Kellam JF. Fracture and Dislocation Classification Compendium-2018. J Orthop Trauma. 2018 Jan;32 Suppl 1:S1-S170. doi: 10.1097/BOT.000000000000001063. PMID: 29256945.
- 2. LAUGE-HANSEN N. Fractures of the ankle. II. Combined experimental-surgical and experimental-roentgenologic investigations. Arch Surg (1920). 1950 May;60(5):957-85. PMID: 15411319. 3. Stringfellow TD, Walters ST, Nash W, Ahluwalia R; Posterior Malleolus Study Group. Management of posterior malleolus fractures: A multicentre cohort study in the United Kingdom. Foot Ankle Surg. 2021 Aug;27(6):629-635. doi: 10.1016/j.fas.2020.08.003. Epub 2020 Aug 31. PMID: 32878722.
- 4. Wire J, Hermena S, Slane VH. Ankle Fractures. 2023 Aug 8. In: StatPearls [Internet]. Treasure Island (FL): StatPearls Publishing; 2024 Jan-. PMID: 31194464

TIMELY REFERRAL AS PER RESOURCE SETTING



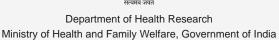



DISTAL FEMUR FRACTURES

ICD-10-S72.402A

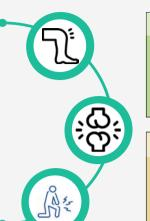

DEFINITION

A break in the metaphysealdiaphyseal junction of the femur and/or involving articular surface of the knee

MECHANISM OF INJURY

- · High-energy trauma in young patients (RTA)
- Low-energy fragility fracture in elderly

Management of patient as per ATLS protocols **Presentation:**

Pain, swelling, deformity above the knee joint

Physical Exam

- Inspect
- Look circumferentially to rule-out an open fracture **Palpate**
- Tenderness at the distal thigh
- Rule out compartment syndrome when pain on \blacktriangleleft passive stretching of toes
- Assess
 - · Any differences in pulse between extremities vascular injury
 - Look for associated injuries (especially floating knee)
- A. Airway and cervical spine B. Breathing and ventilation
- C. Circulation and
- Hemmorhage control
- D. Disability and Neurological status
- E. Exposure and Environment control

Open fracture STW

Fasciotomy and external fixator application

Type C: complete articular

INVESTIGATIONS

RADIOGRAPHS

- AP View
- · Lateral View Look for coronal plane fractures (Hoffa's fracture)

CT SCANS

- · Detailed assessment of fracture pathoanatomy - intra-articular and Hoffa component especially(Type B & C). Desirable -3D Reconstruction.
- Preoperative planning for operative approaches and fixation techniques

CLASSIFICATION

AO/OTA Classification of Distal Femur Fractures

Type A: extra-articular fracture

- Al: Simple
- A2: Metaphyseal wedge and/or fragmented wedge
- A3: Metaphyseal complex

Type B: partial articular fracture

- B1: Lateral condyle, sagittal
- B2: Medial condyle, sagittal
- B3: Frontal







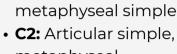

• C1: Articular simple,

fracture

ATLS Management

X-Ray if possible

metaphyseal multi-fragmentary

• C3: Articular multifragmentary

Limb Splintage/Ice packs/elevation

Vascular injury

Osteoporotic Periprosthetic

Multi-system/

Refer to

Vascular injury

Geriatric

patient/

fracture

MANAGEMENT

GOALS OF TREATMENT

- Restore articular congruity in intra-articular fractures
- 2. Reconstruction of extra-articular component
- 3. Length, alignment and rotation should be clinically and flouroscopically confirmed before final fixation

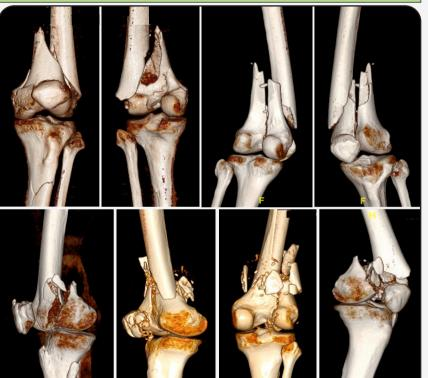

At primary centre Distal femur fracture

· Active bleed - sterile dressing and compression

bandage Suspected compartment syndrome

· Open fracture- sterile dressing

Refer to secondary centre

Stop the bleed

- · Debride for open fracture
- Fasciotomy if warranted for impending compartment syndrome
- · External fixator application
- · Open reduction internal fixation for simple fractures

· If final fixation not possible

- Geriatric patient/Osteoporotic · Periprosthetic fracture
- Multi-system/Vascular injury
 - Refer to tertiary centre
- HDU/ICU management for multi-system injury
- · Fasciotomy if required
- · Vascular repair

Final fixation once swelling subsides/blisters resolve/patient physiologically fit

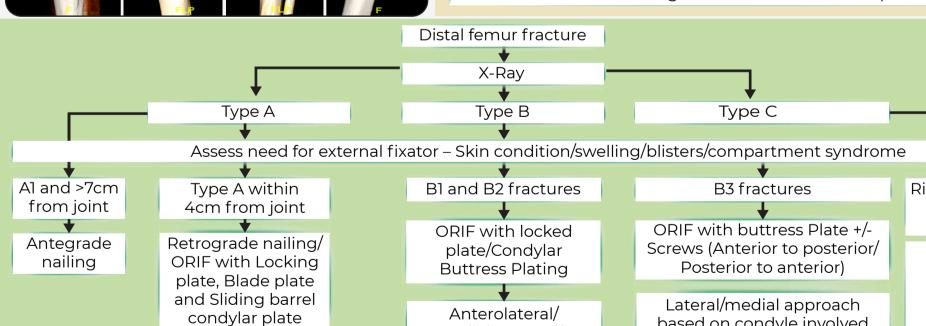

approach Geriatric patients/ Osteoporotic bone

Anterolateral

Council of Medical Research, Ministry of Health & Family Welfare, Government of India.

Nail Plate or Dual plate constructs needed

based on condyle involved OR

Midline parapatellar approach for visualisation and fixation with A to P screws

Rigid anatomic fixation of intra-articular fractures

Single approachanterolateral, medial/lateral parapatellar, Swashbuckler, Gerdy's tubercle osteotomy approach

Placement of void filler – bone graft substitute

ABBREVIATIONS

Antero-posterior Advanced Trauma Life Support High Dependency Unit

AP:

ATLS:

HDU:

ICU: ORIF: Open Reduction and Internal Fixation

Medial approach

OTA: RTA:

Orthopaedic Trauma Association Road Traffic Accident

Intensive Care Unit

1. Coon MS, Best BJ. Distal Femur Fractures. 2023 Jul 31. In: StatPearls [Internet]. Treasure Island (FL): StatPearls Publishing; 2024 Jan -. PMID: 31869139.

2. Pennock AT, Ellis HB, Willimon SC, Wyatt C, Broida SE, Dennis MM, Bastrom T. Intra-articular Physeal Fractures of the Distal Femur: A Frequently Missed Diagnosis in Adolescent Athletes. Orthop J Sports Med. 2017 Oct 10;5(10):2325967117731567.

doi: 10.1177/2325967117731567. PMID: 29051906; PMCID: PMC5639969. 3. Nork SE, Segina DN, Aflatoon K, Barei DP, Henley MB, Holt S, Benirschke SK. The association between supracondylar-intercondylar distal femoral fractures and coronal plane fractures. J Bone Joint Surg Am. 2005 Mar;87(3):564-9. doi:

4. Kolb K, Grützner P, Koller H, Windisch C, Marx F, Kolb W. The condylar plate for treatment of distal femoral fractures: a long-term follow-up study. Injury. 2009 Apr;40(4):440-8. doi: 10.1016/j.injury.2008.08.046. Epub 2009 Mar 13. PMID: 19285670

5. Huang HT, Huang PJ, Su JY, Lin SY. Indirect reduction and bridge plating of supracondylar fractures of the femur. Injury. 2003 Feb;34(2):135-40. doi: 10.1016/s0020-1383(02)00213-9. PMID: 12565021. 6. Canadian Orthopaedic Trauma Society. Are Locking Constructs in Distal Femoral Fractures Always Best? A Prospective Multicenter Randomized Controlled Trial Comparing the Less Invasive Stabilization System With the Minimally Invasive Dynamic

Condylar Screw System. J Orthop Trauma. 2016 Jan;30(1):e1-6. doi: 10.1097/BOT.0000000000000450. PMID: 26429408. 7. Higgins TF, Pittman G, Hines J, Bachus KN. Biomechanical analysis of distal femur fracture fixation: fixed-angle screw-plate construct versus condylar blade plate. J Orthop Trauma. 2007 Jan; 21(1):43-6. doi: 10.1097/BOT.0b013e31802bb372. PMID:

8. McDonald TC, Lambert JJ, Hulick RM, Graves ML, Russell GV, Spitler CA, Bergin PF. Treatment of Distal Femur Fractures With the DePuy-Synthes Variable Angle Locking Compression Plate. J Orthop Trauma. 2019 Sep;33(9):432-437. doi: 10.1097/BOT.0000000000001510. PMID: 31259799.

9. Sanders R, Swiontkowski M, Rosen H, Helfet D. Double-plating of comminuted, unstable fractures of the distal part of the femur. J Bone Joint Surg Am. 1991 Mar;73(3):341-6. PMID: 2002071.

This STW has been prepared by national experts of India with feasibility considerations for various levels of healthcare system in the country. These broad guidelines are advisory, and are based on expert opinions and available scientific evidence. There may be variations in the management of an individual patient based on his/her specific condition, as decided by the treating physician. There will be no indemnity for direct or indirect consequences. Kindly visit the website of ICMR for more information: (icmr.gov.in) for more information. ©Indian



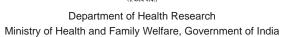



FRACTURE DISTAL END RADIUS

ICD-10-S62

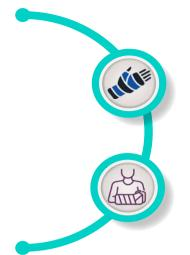

RISK FACTORS

- · Old age
- · Osteoporosis
- · Female
- · Post menopause

PRESENTATION

- · Pain over distal radius
- · Swelling and ecchymosis
- Deformity commonly Dinner fork or spade
- · Painful restriction of wrist motion

EXAMINATION

- · Swelling and ecchymosis
- · Deformity
- · Tenderness
- · Limited active and passive wrist motion

INVESTIGATIONS

Essential: Radiographs of wrist AP, lateral and oblique views

Desirable (In patients with trivial trauma):

Distal radial fractures may be the first opportunity to evaluate and treat osteoporosis to reduce the risk of future fragility fractures

- · Serum calcium, Serum phosphorous, Serum alkaline phosphates
- · Serum vitamin D levels, Serum Parathyroid Hormone (PTH)
- · BMD all three sites

Optional: CT scan for comminuted fractures and for planning surgery

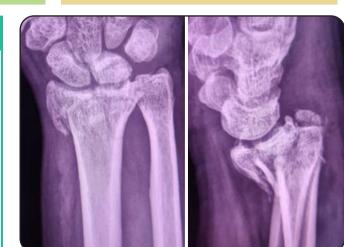

Intra-articular distal radius fracture

MANAGEMENT

PRIMARY CARE

Simple fracture

Refer to higher centre after:

- 1. Adequate analgesia
- 2. Immobilisation of the limb

Open fracture

1. Refer to open fracture STW

Emergent referral:
Open fractures
Neurovascular Deficit
Concomitant trauma
requiring immediate
admission

SECONDARY/TERTIARY CENTRE

Simple fracture

- 1. Adequate analgesia
- 2. Immobilisation of the part

Open fracture

- 1. Look for Median nerve function, dysfunction/compartment syndrome
- 2. Distal radial and ulnar pulses
- 3. Rule out compartment syndrome

TRY INITIAL CLOSED REDUCTION IN ALL DISPLACED RADIUS FRACTURES

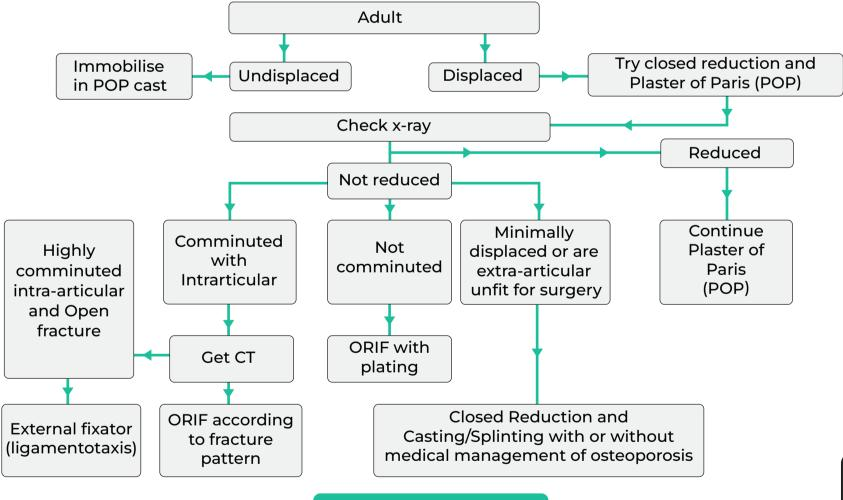

Guidelines for operative intervention

- · Radial shortening of
- >3 mm
- Dorsal tilt of >10 [degrees]
- · Intra-articular step-off of >2 mm

A majority of pediatric distal radius fractures are inherently stable and can be treated with a short period of immobilization with a cast or splint

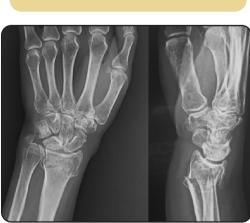

Extra-articular distal radius fracture

FOLLOW UP

- · Conservatively treated fractures are managed for 4-6 weeks in cast
- · To check for fracture displacement, angulation subsidence and fracture healing, serial images are necessary at 1 week and 2 weeks follow up
- · If fracture displaces in follow up, may require re-reduction/surgery
- · Exercises should be initiated early (Shoulder, elbow and finger ROM during cast application and wrist ROM after removal of plaster)

ABBREVATIONS

AP: Antero-posterior **CT**: Computed Tomography

ORIF: Open Reduction and Internal Fixation **ROM**: Range of Motion

ROM: Narige of Modion

REFERENCES

- Wu JC, Strickland CD, Chambers JS. Wrist Fractures and Osteoporosis. Orthop Clin North Am. 2019 Apr;50(2):211-221. doi: 10.1016/j.ocl.2018.10.004. PMID: 30850079.
- 2. Shapiro LM, Kamal RN; Management of Distal Radius Fractures Work Group; Nonvoting Clinical Contributor; Nonvoting Oversight Chairs; Staff of the American Academy of Orthopaedic Surgeons and the American Society for Surgery of the Hand. Distal Radius Fracture Clinical Practice Guidelines-Updates and Clinical Implications. J Hand Surg Am. 2021 Sep;46(9):807-811. doi: 10.1016/j.jhsa.2021.07.014. Epub 2021 Aug 9. PMID: 34384642.
- 3. Oldrini LM, Feltri P, Albanese J, Lucchina S, Filardo G, Candrian C. Volar locking plate vs cast immobilization for distal radius fractures: a systematic review and meta-analysis. EFORT Open Rev. 2022 Sep 19;7(9):644-652. doi: 10.1530/EOR-22-0022. PMID: 36125012; PMCID: PMC9624483.
- 4. Sanderson M, Mohr B, Abraham MK. The Emergent Evaluation and Treatment of Hand and Wrist Injuries: An Update. Emerg Med Clin North Am. 2020 Feb;38(1):61-79. doi: 10.1016/j.emc.2019.09.004. PMID: 31757255.
 5. Liao JCY, Chong AKS. Pediatric Hand and Wrist Fractures. Clin Plast Surg. 2019 Jul;46(3):425-436. doi: 10.1016/j.cps.2019.02.012. PMID: 31103087
 - KEEP A HIGH THRESHOLD FOR INVASIVE PROCEDURES



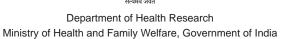



FRACTURE NECK OF FEMUR

ICD-10-S72.0

FEMORAL NECK FRACTURES

· Femoral neck fractures are intracapsular fractures

RISK FACTORS

- · Osteoporosis
- · Advancing age
- · Increased number of comorbidities
- · Increased dependency with Activities of Daily Living (ADL)

SYMPTOMS

- · Severe pain in the hip after fall/ Road Traffic Accident (RTA)
- Limb in a deformed position (usually external rotation) and shortening
- · Unable to move and stand on the injured limb
- · Bruising and swelling around the hip

SIGNS

- Limb is short and externally rotated
- Patient unable to stand or do active straight leg raising
- Marked tenderness at hip joint

FIRST AID

- · Pain relief
- Immobilisation of (Splintage including hip, knee & ankle to minimize movements at fracture site during transport)

RADIOGRAPHS

- · X ray Pelvis with bilateral hips- AP
- Involved hip with thigh AP (with hips in internal rotation to see the entire neck properly) and lateral view

MANAGEMENT

GARDEN CLASSIFICATION

- Type I: Incomplete fracture/Valgus impacted
- Type II: Complete fracture without displacement of the fracture fragments
- Type III: Complete fracture with partial displacement of the fracture fragments
- Type IV: Fracture is complete with total displacement of the fracture fragments

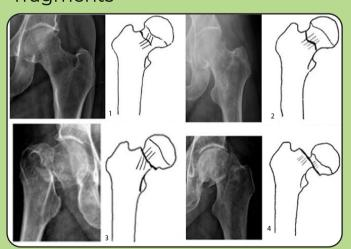

VALGUS/UNDISPLACED (TYPE I & TYPE II)

- · In situ internal fixation at the earliest possible
- Three 6.5 cancellous screws (Threads crossing fracture site) should be placed in inverted triangle or triangular configuration

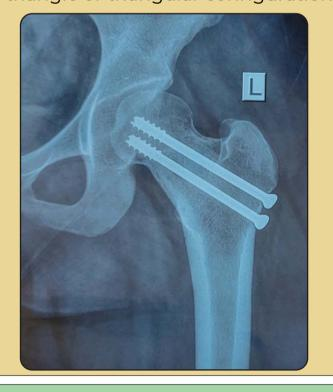

DISPLACED (TYPE III & TYPE IV) UPTO AGE 60 YEARS

- · Closed reduction in anatomical position
- · If closed reduction is not possible then open reduction should be done
- Fracture fixation is performed by either multiple screw fixation or by Dynamic Hip Screw (DHS) with de-rotation screw

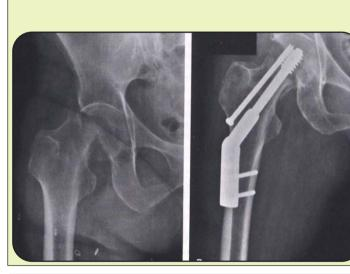

DHS WITH DE-ROTATION SCREW

- · Cervicotrochanteric basal neck femur
- · Pauwel's type III fracture

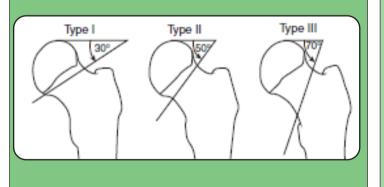

MORE THAN 60 YEARS

- Displaced femoral neck fractures require arthroplasty
 - Unipolar (Austin Moore prosthesis)
 - Modular bipolar prosthesis
 - Total Hip Replacement (THR)

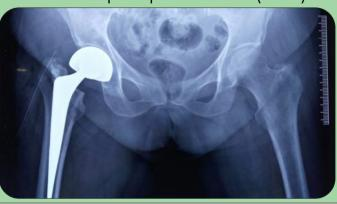

INDICATIONS OF THR

- Intracapsular fracture associated with marked arthritis of the hip
- Pathological fractures in patients more than 60 years

ABBREVATIONS

ADL: Activities of Daily Living

AP: Antero-posterior

DHS: Dynamic Hip Screw

REFERENCES

- 1. Goel SC, Babhulkar SS. Fracture of the neck of femur in adults. Chapter 19A. Orthopaedics for Medical Graduates, Elsevier, 2020.
- 2. Panteli M, Rodham P, Giannoudis PV. Biomechanical rationale for implant choices in femoral neck fracture fixation in the non-elderly. Injury. 2015 Mar;46(3):445-52. doi: 10.1016/j.injury.2014.12.031. Epub 2015 Jan 3. PMID: 25597514.
- 3. Wang F, Zhang H, Zhang Z, Ma C, Feng X. Comparison of bipolar hemiarthroplasty and total hip arthroplasty for displaced femoral neck fractures in the healthy elderly: a meta-analysis. BMC Musculoskelet Disord. 2015 Aug 28;16:229. doi: 10.1186/s12891-015-0696-x. PMID: 26316274; PMCID: PMC4552391.

EARLY SURGICAL TREATMENT IS DESIRABLE





Department of Health Research
Ministry of Health and Family Welfare, Government of India

Standard Treatment Workflow (STW)

HIP OSTEOARTHRITIS

ICD-10-M16. 9

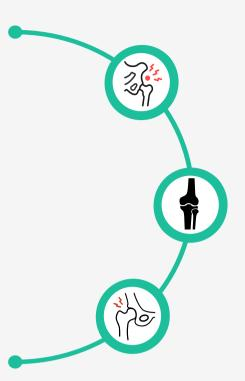

SYMPTOMS & SIGNS

Pain

- During or after movement
- Joint stiffness
- Tenderness
- Loss of flexibility & restricted range of hip movement
- Grating sensation
- Deformity

PRIMARY

· Very rare

SECONDARY

- Developmental dysplasia of hip
- Osteonecrosis
- Failed reconstruction
- Post-traumatic
- Tuberculosis
- Coxa plana (Legg-Calvé-Perthes disease)
- · Slipped capital femoral epiphysis
- Paget's disease
- Hemophilia

MANAGEMENT

CONSERVATIVE MEASURES

- Weight loss
- Non-opioid analgesics (as per need)
- Reasonable activity modification
- Avoid standing for long hours, climbing stairs, squatting, sitting cross legged
- Hip abductor and extensor muscle strengthening exercises and quadriceps exercises
- Ambulatory aids like walking stick

KELLGREN (1963) DESCRIBED 4 GRADES OF HIP OA

- Grade 1 (doubtful OA), Possible narrowing of the joint space medially and possible osteophytes around femoral head
- Grade 2 (mild OA), Definite narrowing of the joint space inferiorly, definite osteophytes and slight sclerosis
- Grade 3 (moderate OA), Marked narrowing of the joint space, slight osteophytes, some sclerosis and cyst formation, and deformity of the femoral head and acetabulum
- Grade 4 (severe OA), Gross loss of joint space with sclerosis and cysts, marked deformity of the femoral head and acetabulum, and large osteophytes

INDICATIONS OF TOTAL HIP REPLACEMENT (THR)

- · Patients with osteoarthritis of hip, Kellgren & Lawrence Grade-IV with following clinical features may require surgery after appropriate conservative treatment has failed
- Deformity & pain that significantly limits the activities of daily living
- · Disabling hip pains that continues even at rest
- · Daily requirements of analgesic
- · Bilateral ankylosis of hip joints

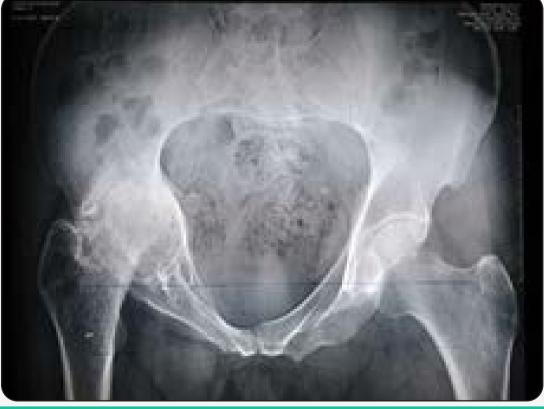

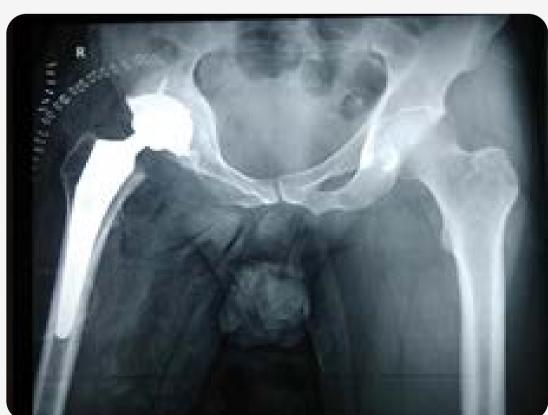

ABBREVIATIONS

OA: Osteoarthritis **THR**: Total Hip Replacement

REFERENCES

- 1. Sinusas K. Osteoarthritis: diagnosis and treatment. Am Fam Physician. 2012 Jan 1;85(1):49-56. Erratum in: Am Fam Physician. 2012 Nov 15;86(10):893. PMID: 22230308.
- 2. Krauss I, Steinhilber B, Haupt G, Miller R, Grau S, Janssen P. Efficacy of conservative treatment regimes for hip osteoarthritis--evaluation of the therapeutic exercise regime "Hip School": a protocol for a randomised, controlled trial. BMC Musculoskelet Disord. 2011 Nov 24;12:270. doi: 10.1186/1471-2474-12-270. PMID: 22114973; PMCID: PMC3252289.
- 3. Kumar P, Sen RK, Aggarwal S, Jindal K. Common hip conditions requiring primary total hip arthroplasty and comparison of their post-operative functional outcomes. J Clin Orthop Trauma. 2020 Mar;11(Suppl 2):S192-S195. doi: 10.1016/j.jcot.2019.02.009. Epub 2019 Feb 10. PMID: 32189938; PMCID: PMC7067986.
- 4. Gandhi R, Perruccio AV, Mahomed NN. Surgical management of hip osteoarthritis. CMAJ. 2014 Mar 18;186(5):347-55. doi: 10.1503/cmaj.121584. Epub 2013 Oct 21. PMID: 24144604; PMCID: PMC3956563.



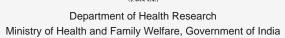



INTERTROCHANTERIC FEMORAL FRACTURES

ICD-10-S72. 14

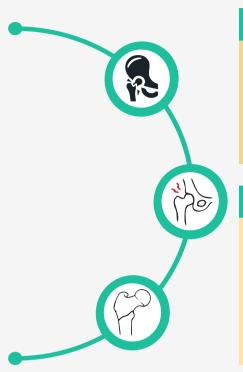

DEFINITION

 Extracapsular fractures of the proximal femur that occur between the greater and lesser trochanter

RISK FACTORS

- Osteoporosis
- · Advancing age
- · Increased number of comorbidities
- Increased dependency with Activities of Daily Living (ADL)

SYMPTOMS AND SIGNS

- Severe pain in the hip after fall/Road Traffic Accident (RTA)
- · Limb in a deformed position (usually external rotation)
- · Unable to move and stand on the injured limb
- · Bruising and swelling around the hip
- · Tenderness at trochanteric level

MANAGEMENT

AO CLASSIFICATION

- AO/OTA type-31-A pertrochanteric fractures:
 31-Al fractures simple
- · 31-A2 fractures multifragmentary -
 - A2.1: detachment of the lesser trochanter
 - A2.2: several intermediate fragments including the lesser trochanter
 - A2.3: several intermediate fragments extending more than 1 cm distal to the lesser trochanter
- 31-A3: fractures fracture line through the lateral femoral wall, anatomically defined as the lateral femoral cortex distal to the greater trochanter

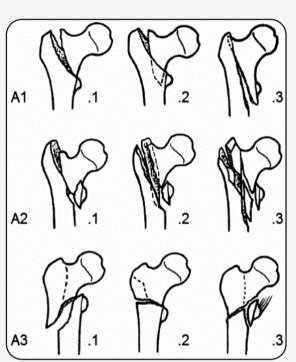

AO CLASSIFICATION

FIRST AID

- Pain relief
- Immobilisation of limb (splintage including hip, knee and ankle to minimize movements at fracture site during transport)

RADIOGRAPHS

- X ray pelvis with bilateral hips- AP
- Involved hip with thigh – AP and lateral

OPERATIVE MANAGEMENT

- The mainstay of treatment is fixation with a dynamic hip screw (DHS) or proximal femoral Intramedullary nail
- Stable FRACTURE -intact posteromedial cortex-Association of osteosynthesis (Ao) type Al and A2.1 -DHS
- Unstable FRACTURE broken posteromedial cortex-Association of osteosynthesis (Ao) type A3 & A2.2 & A2.3
- Proximal femoral Intramedullary nail

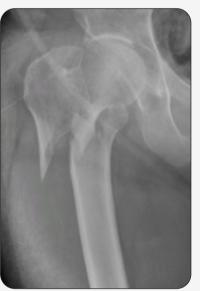

31-A2

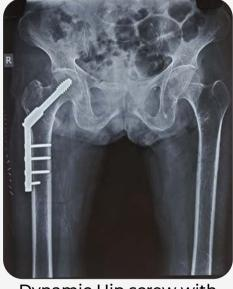

Dynamic Hip screw with plating post operative Xray

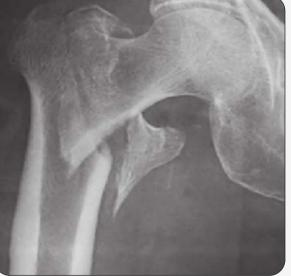

31-A3

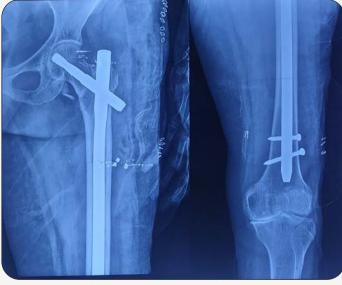

Proximal femoral nail A2 Post operative Xray

ARTHROPLASTY - INDICATIONS (RARE)

- · Revision for failed internal fixation
- · Associated pre-existing severe hip arthritis
- Severely osteoporotic bone that is unlikely to hold internal fixation

Red flag signs

Excessive Bruising/hematoma or any distal neurovascular deficit

Nonoperative treatment to be considered in patients with severe comorbidities not fit for surgery understanding high risks of pneumonia, urinary tract infection, decubitus ulcers, deep vein thrombosis and mortality

ABBREVIATIONS

ADL: Activities of Daily Living **AP:** Antero - posterior

DHS: Dynamic Hip Screw

RTA: Road Traffic Accident

REFERENCES

- Hernández-Pascual C, Santos-Sánchez JÁ, García-González JM, Silva-Viamonte CF, Pablos-Hernández C, Ramos-Pascua L, Mirón-Canelo JA. Long-term outcomes
 of distal locking in extracapsular fractures treated with trochanteric Gamma3 nails. J Orthop Traumatol. 2021 Nov 26;22(1):48. doi: 10.1186/s10195-021-00609-4.
 PMID: 34825977; PMCID: PMC8620307.
- 2. Caiaffa V, Vicenti G, Mori C, Panella A, Conserva V, Corina G, Scialpi L, Abate A, Carrozzo M, Petrelli L, Picca G, Aloisi A, Rollo G, Filipponi M, Freda V, Pansini A, Puce A, Solarino G, Moretti B. Is distal locking with short intramedullary nails necessary in stable pertrochanteric fractures? A prospective, multicentre, randomised study. Injury. 2016 Oct;47 Suppl 4:S98-S106. doi: 10.1016/j.injury.2016.07.038. Epub 2016 Aug 11. PMID: 27523625.
- 3. Kane P, Vopat B, Paller D, Koruprolu S, Daniels AH, Born C. A biomechanical comparison of locked and unlocked long cephalomedullary nails in a stable intertrochanteric fracture model. J Orthop Trauma. 2014 Dec;28(12):715-20. doi: 10.1097/BOT.00000000000165. PMID: 24978941; PMCID: PMC4573403.

EARLY SURGERY DECREASE COMPLICATIONS AND MORTALITY



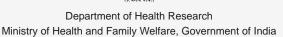



LOWER BACK PAIN

ICD-10-M54. 2

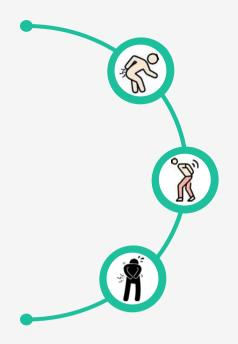

HISTORY

- · Lower back pain-acute or chronic
- Severity of pain
- · Site and onset of pain
- Radiation of pain
- Associated features such as fever. trauma, weight lifting, associated tingling or numbness
- History related to Pelvic Inflammatory disease (PID)- if positive-refer to Gynecologist
- Anticonvulsants and steroids intake

RED FLAG SIGNS

- Features of Cauda Equina Syndrome including sudden onset of loss of bladder/bowel control, saddle anesthesia and weakness of lower limbs
- · Severe worsening pain, especially at night or when lying down
- · Significant history of trauma
- Weight loss, history of cancer, fever
- Use of prolonged steroids or intravenous drugs
- First episode of severe pain in patient over 50 years of age

Conduct a full assessment including

- · History taking
- · Physical and neurological examination
- · Evaluation of red flags
- · Psychosocial risk factors



Acute and Sub acute-duration less than 12 weeks

- Consider analgesics for short duration
 - Acetaminophen
 - NSAIDs
 - Short course muscle relaxants
 - Use opioids (short duration) if not responding to above analgesics
- Recommend back strengthening exercises and/ or physical activity (when pain becomes bearable), avoid heavy weight lifting activities
- · Prescribe self-care strategies
 - Alternating cold and heat therapy
 - Continuation of Activities of Daily Living as tolerated
- · Encourage early return to work
- · Educate patient that low back pain usually resolves with time

Re-assess at 2-6 weeks (including Red Flags) if patient is not returning to normal function or symptoms are worsening

Chronic-duration greater than 12 weeks

- Consider lab test and imaging (X -rays)
- Prescribe back strengthening exercises or therapeutic exercise
- Analgesic options
 - Acetaminophen
 - NSAIDs
 - Short term muscle relaxant for flare-ups
- Pain not responding to above
 - Opioids for short term in severe pain
 - Low dose antidepressants for short duration
- Other modalities
 - Physiotherapy
 - TENS as adjunct to active therapy etc
- If pain still does not subside then consider Referral
- Modalities at Referral centre
 - Multidisciplinary chronic pain program/ clinic
 - Epidural steroids (for short-term relief of radicular pain)
 - · Surgery in carefully selected patients after expert opinion and based on indications

Consider lab test and imaging* Consider Referral

- Physical therapist
- Orthopeadic surgeon (for unresolving radicular symptoms)
- Multidisciplinary pain program (if not returning) to work)

*Based on provisional diagnosis - Lab and imaging Test

- Lab tests
 - Hemogram with ESR and CRP
- Imaging
 - X rays LS Spine- Anteroposterior (AP) and lateral
 - MRI LS spine
 - DEXA Scan- suspected osteoporosis

ABBREVIATIONS

CRP: C-reactive Protein **DEXA**: Dual-energy X-ray Absorptiometry LS: Lumbo-Sacral

ESR: Erythrocyte Sedimentation Rate MRI: Magnetic Resonance Imaging NSAIDs: Non-Steroidal Anti-inflammatory Drugs PID: Pelvic Inflammatory Disease **TENS**: Transcutaneous Electrical Nerve Stimulation

REFERENCES

- 1. Oliveira CB, Maher CG, Pinto RZ, Traeger AC, Lin CC, Chenot JF, van Tulder M, Koes BW. Clinical practice guidelines for the management of non-specific low back pain in primary care: an updated overview. Eur Spine J. 2018 Nov;27(11):2791-2803. doi: 10.1007/s00586-018-5673-2. Epub 2018 Jul 3. PMID: 29971708.
 - Arnau JM, Vallano A, Lopez A, Pellisé F, Delgado MJ, Prat N. A critical review of guidelines for low back pain treatment. Eur Spine J. 2006 May;15(5):543-53. doi:
- 10.1007/s00586-005-1027-y. Epub 2005 Oct 11. PMID: 16217664; PMCID: PMC3489347. Verhagen AP, Downie A, Popal N, Maher C, Koes BW. Red flags presented in current low back pain guidelines: a review. Eur Spine J. 2016 Sep;25(9):2788-802. doi:
- 10.1007/s00586-016-4684-0. Epub 2016 Jul 4. PMID: 27376890. Koes BW, van Tulder M, Lin CW, Macedo LG, McAuley J, Maher C. An updated overview of clinical guidelines for the management of non-specific low back pain in primary
- care. Eur Spine J. 2010 Dec;19(12):2075-94. doi: 10.1007/s00586-010-1502-y. Epub 2010 Jul 3. PMID: 20602122; PMCID: PMC2997201. Ladeira CE. Evidence based practice guidelines for management of low back pain: physical therapy implications. Rev Bras Fisioter. 2011 May-Jun;15(3):190-9. doi:
- 10.1590/s1413-35552011000300004. PMID: 21829982. Dagenais S, Tricco AC, Haldeman S. Synthesis of recommendations for the assessment and management of low back pain from recent clinical practice guidelines. Spine J.
- 2010 Jun;10(6):514-29. doi: 10.1016/j.spinee.2010.03.032. PMID: 20494814

Mirovsky Y. [Guidelines for the prevention of low back pain]. Harefuah. 2007 Apr;146(4):272-3, 318. Hebrew. PMID: 17476933.

Murphy AY, van Teijlingen ER, Gobbi MO. Inconsistent grading of evidence across countries: a review of low back pain guidelines. J Manipulative Physiol Ther. 2006 Sep;29(7):576-81, 581.e1-2. doi: 10.1016/j.jmpt.2006.07.005. PMID: 16949948.







NECK PAIN

ICD-10-M54. 2

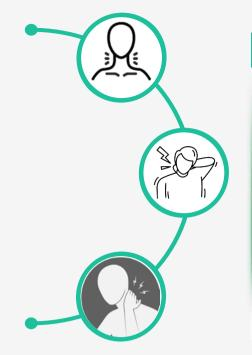

HISTORY

- · Acute or chronic
- · Severity of pain
- · Site and onset of pain
- · Radiation of pain
- · Associated features such as fever. trauma, weight lifting, associated tingling or numbness
- · Anticonvulsants and steroids intake

RED FLAG SIGNS

- Features of neurological deficit including sudden onset of loss of bladder/ bowel control, numbness/paresthesias/weakness of upper limbs or lower limbs
- Severe worsening pain, especially at night or when moving the neck
- Significant history of trauma
- Weight loss, fever, history of cancer
- Use of prolonged steroids or intravenous
- First episode of severe pain in patient over 50 years of age

Conduct a full assessment including

- · History taking
- · Physical and neurological examination
- · Evaluation of red flags
- · Psychosocial risk factors

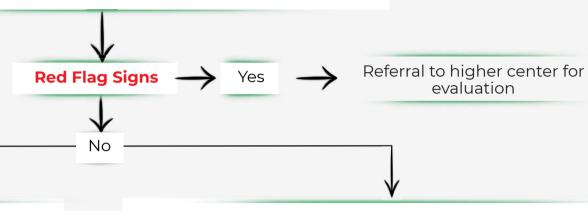

Acute and Sub acute (Duration - less than 12 weeks)

Use opioids (short duration) if not responding

Consider analgesics for short duration

Short course muscle relaxants

· Immobilize neck in acute stage. Once pain

subsides - start neck strengthening exercises

· Recommend neck strengthening exercises and/or

physical activity (when pain becomes bearable)

to above analgesics

and/or physical activity

Acetaminophen/PCM and NSAIDs

- Consider lab test and imaging (X -rays)
 - Prescribe neck strengthening exercises or therapeutic exercises

Chronic (Duration - greater than 12 weeks)

- Analgesic options
 - Acetaminophen/Paracetamol (PCM)
 - NSAIDs
 - Short term muscle relaxant for flare-ups
- Pain not responding to above
 - Opioids for short term in severe pain
 - Low dose antidepressants for short duration
- Other modalities
 - Physiotherapy
 - TENS as adjunct to active therapy etc
- If pain still does not subside then consider Referral

Alternating cold and heat therapy

· Prescribe self-care strategies

· Avoid lifting heavy weights

- Continuation of Activities of Daily Living as
- · Encourage early return to work
- Educate patient that neck pain usually resolves with time

Re-assess at 2-6 weeks (including Red Flags) if patient is not returning to normal function or symptoms are worsening

Consider lab test and imaging* Consider Referral

- Physical therapist
- Orthopaedic surgeon (for unresolving radicular symptoms)
- Multidisciplinary pain program (if not returning to work)

*Based on provisional diagnosis - Lab and imaging Test

- · Lab tests
 - Hemogram with ESR and CRP
- Imaging
 - X rays Cervical Spine- AP and lateral
 - MRI Cervical spine

· Modalities at Referral centre

- Multidisciplinary chronic pain program/clinic
- Surgery in carefully selected patients after expert opinion and based on indications

ABBREVIATIONS

AP: Antero-Posterior **CRP**: C-reactive Protein

NSAIDs: Non-Steroidal Anti-Inflammatory Drugs

ESR: Erythrocyte Sedimentation Rate MRI: Magnetic Resonance Imaging

TENS: Transcutaneous Electrical Nerve Stimulation

REFERENCES

- 1. Nouri A, Tessitore E, Molligaj G, Meling T, Schaller K, Nakashima H, Yukawa Y, Bednarik J, Martin AR, Vajkoczy P, Cheng JS, Kwon BK, Kurpad SN, Fehlings MG, Harrop JS, Aarabi B, Rahimi-Movaghar V, Guest JD, Davies BM, Kotter MRN, Wilson JR. Degenerative Cervical Myelopathy: Development and Natural History [AO Spine RECODE-DCM Research Priority Number 2]. Global Spine J. 2022 Feb;12(1_suppl):39S-54S. doi: 10.1177/21925682211036071. PMID: 35174726; PMCID: PMC8859703.
- Fehlings MG, Tetreault LA, Riew KD, Middleton JW, Aarabi B, Arnold PM, Brodke DS, Burns AS, Carette S, Chen R, Chiba K, Dettori JR, Furlan JC, Harrop JS, Holly LT, Kalsi-Ryan S, Kotter M, Kwon BK, Martin AR, Milligan J, Nakashima H, Nagoshi N, Rhee J, Singh A, Skelly AC, Sodhi S, Wilson JR, Yee A, Wang JC. A Clinical Practice Guideline for the Management of Patients With Degenerative Cervical Myelopathy: Recommendations for Patients With Mild, Moderate, and Severe Disease and Nonmyelopathic Patients With Evidence of Cord Compression. Global Spine J. 2017 Sep;7(3 Suppl):70S-83S. doi: 10.1177/2192568217701914. Epub 2017 Sep 5. PMID: 29164035; PMCID: PMC5684840
- Davies BM, Mowforth OD, Smith EK, Kotter MR. Degenerative cervical myelopathy. BMJ. 2018 Feb 22;360:k186. doi: 10.1136/bmj.k186. PMID: 29472200; PMCID: PMC6074604.



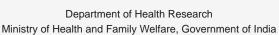



OPEN FRACTURES

ICD-10-S82.891B

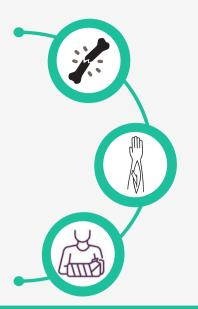

A fracture is considered open when there is communication between the fracture and/or the fracture hematoma and the external environment

CLINICAL EXAMINATION

Management of patient as per ATLS protocols Systematic inspection of each limb is critical Expose the entire extremity

- · Size of skin wounds
- · Muscle crush or loss
- · Periosteal stripping or bone loss
- · Contamination
- · Clinical photography of wound is a must

Reassess Neurovascular status

· Neurovascular status assessment

GOALS OF TREATMENT

First Preserve life

Preserve limb

Preserve function
Prevention of infection
Fracture stabilization
Soft tissue coverage

FRACTURE (IF POSSIBLE)

MANAGEMENT

*ANTIBIOTIC - WHICH, WHEN AND FOR HOW LONG?

Single most important factor in reducing the infection rate - early administration of antibiotics - ideally within 1 hour of injury

- Cephalosporin (cefuroxime 1.5 gm) 3 doses 8 hours apart
- Type III Add aminoglycoside (gentamycin 5mg/kg every 24 hours)
- Duration 3 days after wound closure
- Potential soil contamination Add metronidazole
 500 mg IV every 8 hours
- · Consider Aspirin in case of prolonged immobilisation
- Look for signs of DVT and embolism

REFERRAL

Ensure Splintage is done, Analgesic IV/IM Diclofenac single dose is given. Patient is kept NPO and IV fluid (RL) is started

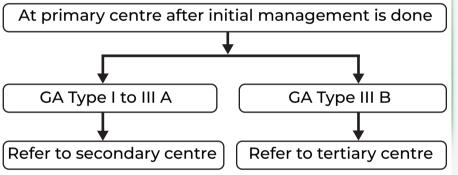

SURGICAL WOUND DECONTAMINATION

- Prior to formal debridement the wound should be handled only to remove gross contamination
- 'Mini-washouts' outside the operating theatre environment are not indicated
- Debride all devitalized structures skin, muscle, bones ('When in doubt, take it out)
- · Irrigation: Low to medium pressure; normal saline
- Rule of 3 (Type 1 3L; Type 2 6L; Type 3 9L)
- Send cultures
- Fracture stabilization with fresh instruments once debridement is complete
- Grade I to IIIA Early internal fixation With definitive skin cover
- Grade IIIA and IIIB Provisional stabilization of fracture with wound management when definitive skin cover is not possible

GA TYPE III B/III C

Managed at tertiary centre

Multidisciplinary approach - 'Orthoplastic'

III C injuries may require CT angiogram/doppler study

WOUND CLOSURE

- Recommendation is primary closure of Type I, Type II and a few selected Type IIIA fracture – but avoid tension at closure site
- Coverage of III A and III B after proper debridement and cleaning. May require one or two or more formal debridements
- Definitive soft tissue closure or coverage should be aimed within 72 hours of injury if it cannot be performed at the time of debridement

OBVIOUS BLEED INITIAL EMERGENCY TREATMENT Controlled No obvious bleed Apply local pressure Does not stop Antibiotics* and Tetanus prophylaxis Pack the wound Remove gross contamination **Look for Compartment** with gentle saline wash syndrome Pain on passive stretching Cover with saline gauze **Pallor P**araesthesia Do not debride/suture in ED If suspected **P**aralysis urgent referral Pulselessness to higher centre Assess Neurovascular status for immediate fasciotomy Reduction, realignment, splintage **GET X-RAY TO ASSESS UNDERLYING**

| GUSTILO-ANDERSON CLASSIFICATION | | | | | |
|----------------------------------|---------------|-----------------|--------------------|--------------------|--------------------|
| | I | II | III-A | III-B | III-C |
| Energy of mechanism | Low | Moderate | High | High | High |
| Wound size | <1 cm | 1 to 10 cm | >10 cm | >10 cm | >10 cm |
| Soft tissue injury | Low | Moderate | Extensive | Extensive | Extensive |
| Contamination | No | Low | Severe | Variable | Variable |
| Fracture pattern/ comminution | Simple /no | Simple/ Some | Complex /Severe | Complex /Severe | Complex /Severe |
| Soft tissue coverage | Yes | Yes | Yes | No | Variable |
| Vascular injury | No | No | No | No | Yes |

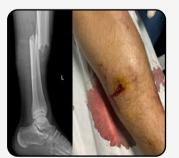

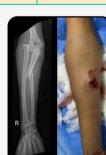

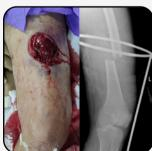

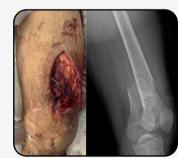

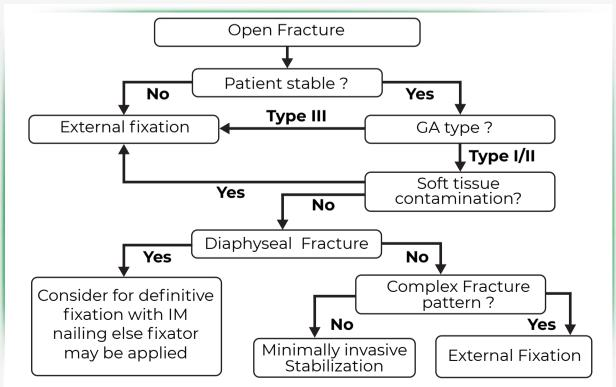

ABBREVIATIONS

ATLS: Advanced Trauma Life Support **CT:** Computed Tomography

ED: Emergency Department

GA: Gustilo Anderson **IM Nail:** Intramedullary Nail **IV/IM:** Intravenous/Intramuscular

NPO: Nil Per Oral **RL:** Ringer's Lactate

DEFEDENCES

- Sagi HC, Patzakis MJ. Evolution in the Acute Management of Open Fracture Treatment? Part 1. J Orthop Trauma. 2021 Sep 1;35(9):449-456. doi: 10.1097/BOT.000000000000002094. PMID: 34415869.
- 4. Eccles, Simon & Handley, Bob & Khan, Umraz & Nanchahal, Jagdeep & Nayagam, Selvadurai & McFadyen, Iain. (2020). Standards for the Management of Open Fractures. 10.1093/med/9780198849360.001.0001.

EARLY ADMINISTRATION OF ANTIBIOTICS AND REFERRAL AS PER RESOURCE SETTING



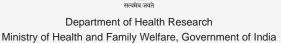



OSTEOARTHRITIS OF KNEE JOINT

ICD-10-M19. 9

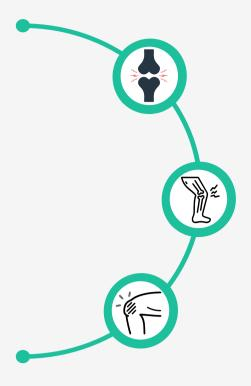

SYMPTOMS

- · Pain that increases with activity & relieves with rest
- · Joint stiffness especially in the morning or after a period of rest for short duration
- · Decrease in Range of Motion (ROM) of the knee, making it difficult to stand from sitting position, get in and out of chair or car, stair climbing, or walk
- · Creaking, crackling sounds on movement of knee
- · Swelling and feeling of warmth in the joint may be present

SIGNS

- · Joint line tenderness
- · Patello-femoral crepitus
- Decreased ROM
- · Deformity (commonly flexion and varus)
- · Joint effusion and synovial thickening may be present

INVESTIGATION

- · X-rays
- · Bilateral Knee AP (standing) and lateral views

MANAGEMENT

KELLGREN AND LAWRENCE (RADIOLOGICAL) CLASSIFICATION OSTEOARTHRITIS OF KNEE

Classification

- **Grade 0:** No radiographic features of OA are present
- Grade 1: Doubtful Joint Space Narrowing (JSN) and possible osteophytic lipping
- Grade 2: Definite osteophytes and possible JSN on anteroposterior weight-bearing radiograph
- Grade 3: Multiple osteophytes, definite JSN, sclerosis, possible bony deformity
- Grade 4: Large osteophytes, marked JSN, severe sclerosis and definite bony deformity
- High tibial osteotomy may be considered in younger patients with significant varus deformity

Indications of surgery for total knee replacement

Patients with osteoarthritis Kellgren and Lawrence grade 4 with following features may require surgery after appropriate conservative treatment has failed

- · Severe knee pain or stiffness that limits activities of daily living including walking, climbing stairs, and getting in and out of chairs
- · Patient unable to walk short distances (due to significant knee pain) and requires use of a cane/walker
- · Regular analgesic requirement over a long period
- · Moderate or severe knee pain while on rest either day or night
- Severe deformity

CONSERVATIVE TREATMENT

- Topical NSAIDs
- Oral Acetaminophen
- · Oral NSAIDs (If not contraindicated) as and when required
- · Quadriceps strengthening and Hamstring stretching exercises
- Lifestyle modifications such as avoid cross legged sitting and squatting and stair climbing wherever possible
- Weight loss

CONTRAINDICATIONS FOR KNEE REPLACEMENT

- Recent or current knee sepsis
- Remote source of ongoing infection
- · Extensor mechanism discontinuity or severe dysfunction
- · Recurvatum deformity secondary to neuromuscular weakness
- · Presence of a painless, well-functioning knee arthrodesis

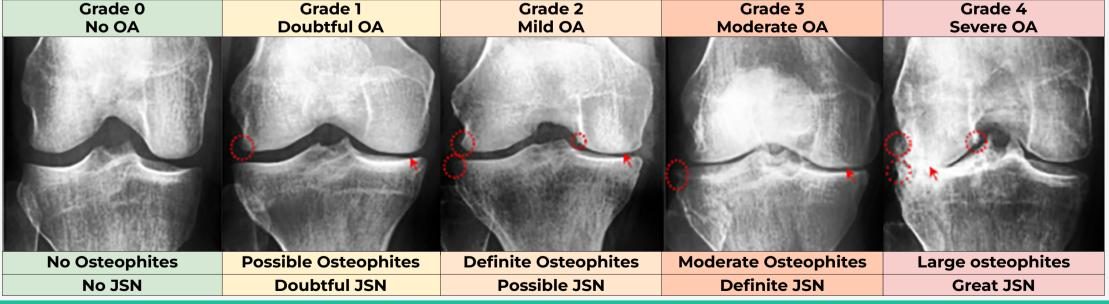

ABBREVIATIONS

AP: Antero-posterior NSAIDs: Non-steroidal Anti-inflammatory Drugs

OA: Osteoarthritis

REFERENCES

- KELLGREN JH, LAWRENCE JS. Radiological assessment of osteo-arthrosis. Ann Rheum Dis. 1957 Dec;16(4):494-502. doi: 10.1136/ard.16.4.494. PMID: 13498604; PMCID: PMC1006995.
- 2. Paradowski PT. Osteoarthritis of the knee: assessing the disease. Health Care Curr Rev. 2014;2(2):e103
- Management of Osteoarthritis of the Knee (Non-Arthroplasty). Evidence-Based Clinical Practice Guideline. The American Academy of Orthopaedic Surgeons Board of Directors. August 30, 2021
- 4. Rönn K, Reischl N, Gautier E, Jacobi M. Current surgical treatment of knee osteoarthritis. Arthritis. 2011;2011:454873. doi: 10.1155/2011/454873. Epub 2011 Apr 26. PMID: 22046517; PMCID: PMC3200113.



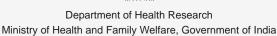



TIBIAL PLATEAU FRACTURES

ICD-10-S82.109A

Lateral split

fracture

Type 1

Type 4

Medial plateau

fracture

DEFINITION

A fracture involving the proximal end of the tibia which may or may not extend to the articular surface and/or diaphyseal region

MECHANISM OF INJURY

 High-energy trauma in young patients (RTA)

Lateral Pure

depression

fracture

Type 3

Metaphyseal-

diapyseal dissociation

· Low-energy falls in elderly

RADIOGRAPHS

Lateral View – Posterior fracture component

Lateral Split-

depressed

fracture

Type 2

Bicondylar

fracture

AP View – Schatzker classification

- Management of patient as per ATLS protocols **Presentation:**
- · Pain, swelling, deformity at or below the

PHYSICAL EXAM

- Look circumferentially to rule-out an open-
- Tenderness below the knee
- Rule out compartment syndrome (blisters, ecchymosis, swelling, pain out of proportion)
 - Look for distal neurovascular deficit
- A. Airway and cervical spine
- B. Breathing and ventilation
- C. Circulation and haemorrhage control D. Disability and neurological
- E. Exposure and environment control

Open Fractures - STW

Urgent referral to higher centre for consideration for Fasciotomy and External Fixator application

INVESTIGATIONS

CT SCANS REQUIRED FOR

- Detailed assessment of fracture pathoanatomy & Preoperative planning
- Column classification Luo

LOW ENERGY INJURY

Preferable to get a CT scan

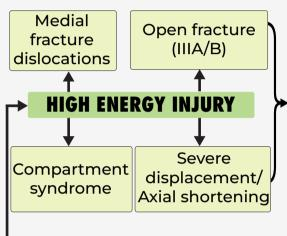

· One column fracture is defined as an independent articular depression with a break in the column

THREE COLUMN CLASSIFICATION (LUO)

Zero-column fracture = purely articular

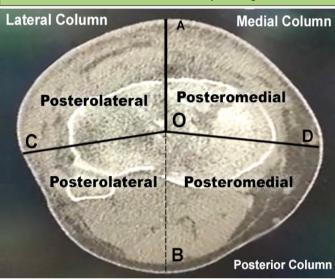

Plate application is based on the column concept. Attempt to reduce and fix each column individually

MANAGEMENT

GOALS OF TREATMENT

Restoration of joint stability

- · Anatomical reduction of the articular surface
- Restoration of the mechanical axis of the lower limb

Screws alone

- Simple split
- Depressed fracture elevated percutaneously

Hybrid External fixator/Ilizarov: Poor skin condition, post fasciotomy

Refer to tertiary centre

IMPLANT OPTIONS

May

consider

for knee

fixator

prior to CT scan

Span

Scan

Plan

spanning External

Anatomical locking plates

- Buttressing against shear forces or Neutralizing rotational forces
- Additionally Rim plates/fragment specific small plates/bone graft substitutes may be used on case

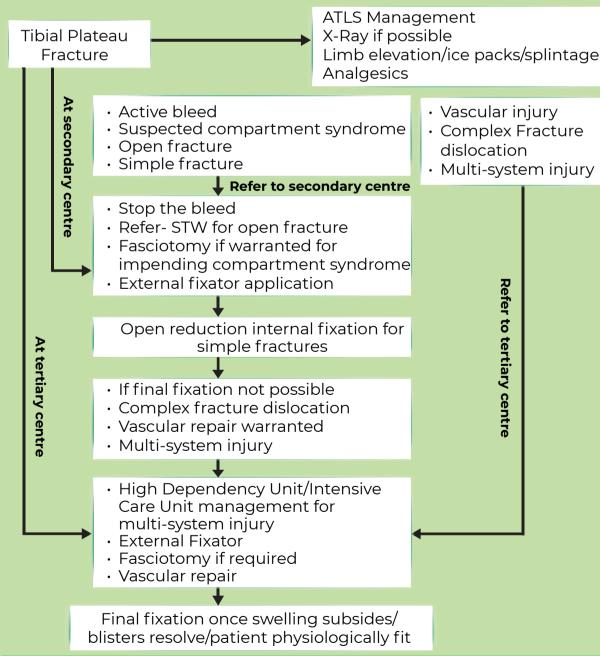

Tibial Plateau Fracture X-Ray Assess need for external fixator-Skin condition/ swelling/blisters/compartment syndrome Open reduction internal fixation should be performed only after appearance of "wrinkle sign" Schatzker 4 Schatzker 1 to 3 Anterolateral Medial or posteromedial approach approach based on column involved Articular surface reconstruction by elevating Fracture depression reduction using bone punch via lateral fracture Fixation with split/medial Antiglide plate window

> (Type 2 and 3 fractures)

Placement of

raft screws

and/or plate

Schatzker 5 & 6 Based on the column conceptapproach to each column must be made and all

> First fix one fragment anatomically (usually posteromedial)

columns to be

fixed

Elevate the articular depression if present

Fix each fragment with anatomical locking plates

ABBREVIATIONS

ATLS: Advancd Trauma Life Support

CT: Computed Tomography

RTA: Road Traffic Accident

- 1. Malik S, Herron T, Mabrouk A, Rosenberg N. Tibial Plateau Fractures. 2023 Apr 22. In: StatPearls [Internet]. Treasure Island (FL): StatPearls Publishing; 2024 Jan-. PMID: 29261932.
- 2. Kabra A, Mittal S, Mukherjee K, Kumar A, Chowdhury B, Trikha V. 3D mapping: has the mystery of proximal tibia fractures been solved? Eur J Orthop Surg Traumatol. 2023 Oct;33(7):3001-3010. doi: 10.1007/s00590-023-03520-2. Epub 2023 Mar 19. PMID: 36934361. 3. Rudran B, Little C, Wiik A, Logishetty K. Tibial Plateau Fracture: Anatomy, Diagnosis and Management. Br J Hosp Med (Lond). 2020 Oct 2;81(10):1-9. doi: 10.12968/hmed.2020.0339. Epub 2020
- 4. Luo CF, Sun H, Zhang B, Zeng BF. Three-column fixation for complex tibial plateau fractures. J Orthop Trauma. 2010 Nov;24(11):683-92. doi: 10.1097/BOT.0b013e3181d436f3. PMID: 20881634. 5. Trikha V, Gaba S, Agrawal P, Das S, Kumar A, Chowdhury B. CT based management of high energy tibial plateau fractures: A retrospective review of 53 cases. J Clin Orthop Trauma. 2019 Jan-Feb;10(1):201-208. doi: 10.1016/j.jcot.2017.11.005. Epub 2017 Nov 21. PMID: 30705560; PMCID: PMC6349673.
- 6. Prat-Fabregat S, Camacho-Carrasco P. Treatment strategy for tibial plateau fractures: an update. EFORT Open Rev. 2017 Mar 13;1(5):225-232. doi: 10.1302/2058-5241.1.000031. PMID: 28461952;
- 7. Schatzker J, McBroom R, Bruce D. The tibial plateau fracture. The Toronto experience 1968--1975. Clin Orthop Relat Res. 1979 Jan-Feb;(138):94-104. PMID: 445923. 8. Kfuri M, Schatzker J. Revisiting the Schatzker classification of tibial plateau fractures. Injury. 2018 Dec;49(12):2252-2263. doi: 10.1016/j.injury.2018.11.010. PMID: 30526924.
- 9. Kokkalis ZT, Iliopoulos ID, Pantazis C, Panagiotopoulos E. What's new in the management of complex tibial plateau fractures? Injury. 2016 Jun;47(6):1162-9. doi: 10.1016/j.injury.2016.03.001. Epub 2016 Mar 3. PMID: 26989043.

LOOK FOR RED FLAGS AND ACT TIMELY

This STW has been prepared by national experts of India with feasibility considerations for various levels of healthcare system in the country. These broad guidelines are advisory, and are based on expert opinions and available scientific evidence. There may be variations in the management of an individual patient based on his/her specific condition, as decided by the treating physician. There will be no indemnity for direct or indirect consequences. Kindly visit the website of ICMR for more information: (icmr.gov.in) for more information. ©Indian Council of Medical Research, Ministry of Health & Family Welfare, Government of India.